Figure 1S. Nerve biopsy sites

### a. Two-Stage Reconstruction with CFNG



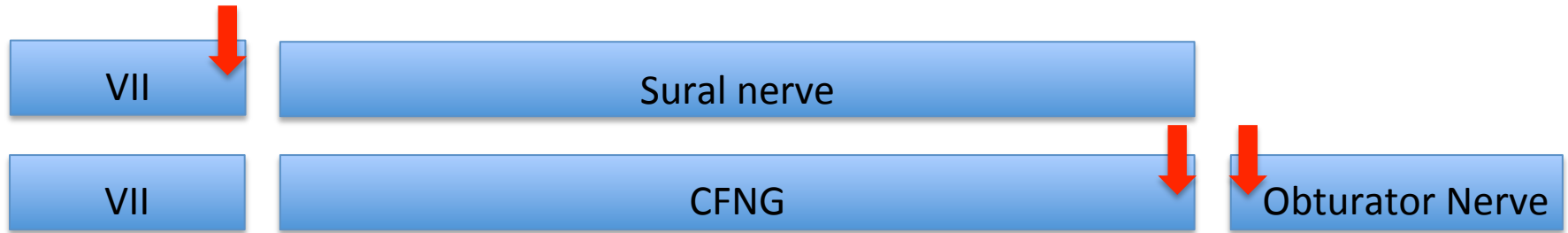

### b. Single-Stage Reconstruction with Masseteric Nerve

