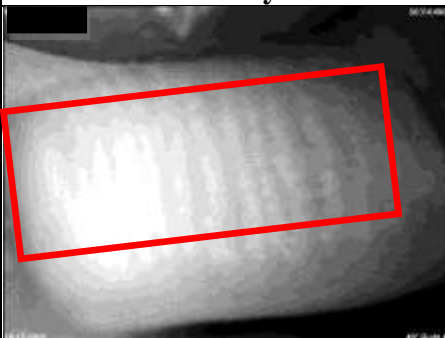
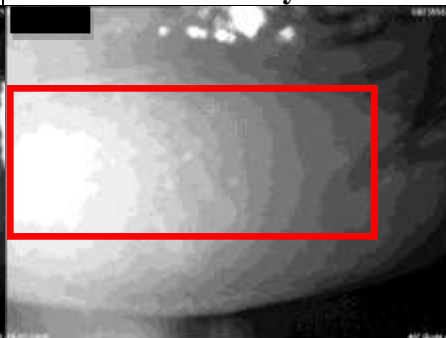
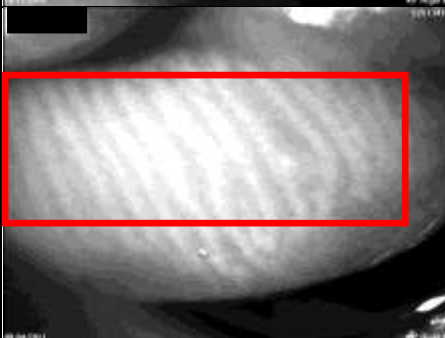
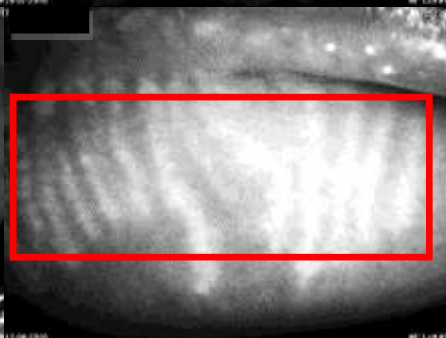

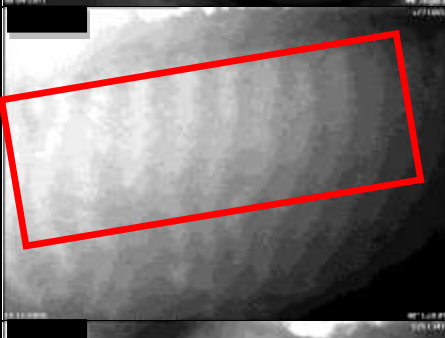
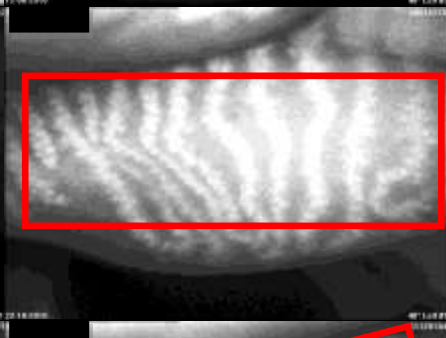
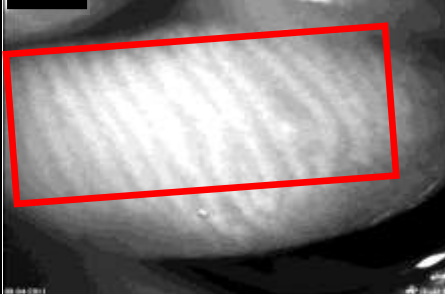
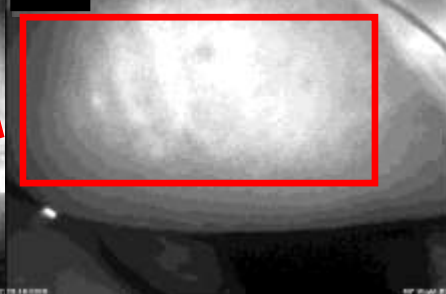


## Supplementary Material S4- Grading of meibomian glands

Healthy	Intermediate	Unhealthy
		
		
		
		
<ol style="list-style-type: none"> <li>1. <b>Zebra-like distribution</b> of glands with even spaces in between glands (small degree of twistedness acceptable)</li> <li>2. <b>Even length and thickness</b> of glands (1 or 2 shorter glands acceptable)</li> <li>3. Glands <b>evenly distributed</b> along the entire eyelid margin</li> </ol>	<ol style="list-style-type: none"> <li>1. <b>Twistedness</b> of glands suggesting orifice blockage</li> <li>2. <b>Uneven length and thickness</b> of glands</li> <li>3. <b>Unequal spaces</b> between glands</li> <li>4. <b>Loss of glands in less than 50%</b> of the area of interest (box)</li> </ol>	<ol style="list-style-type: none"> <li>1. <b>Loss of glands in at least 50 %</b> of the area of interest (box)</li> </ol>